



Karen Weber 1 ▼



Neuropathology Quizzes Neuromuscular Quiz **Preview Test: Neuromuscular Quiz 1**

Edit Mode is: ● ON ?

Preview Test: Neuromuscular Quiz 1

Test Information

Description
Instructions
Multiple Attempts This test allows multiple attempts.
Force Completion This test can be saved and resumed later.

⌵ Question Completion Status:

Save All Answers

Save and Submit

QUESTION 1

1 points

Save Answer

The structures shown are indicative of:



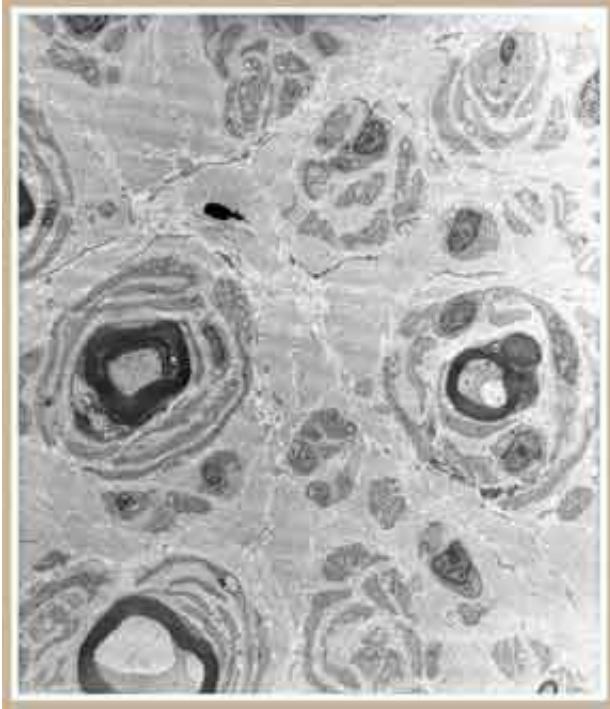

- Axonal regeneration
- Chronic remyelination
- Parasites
- Ischemia

QUESTION 2

1 points

Save Answer

In this H & E-stained paraffin section, the bluish fiber is:



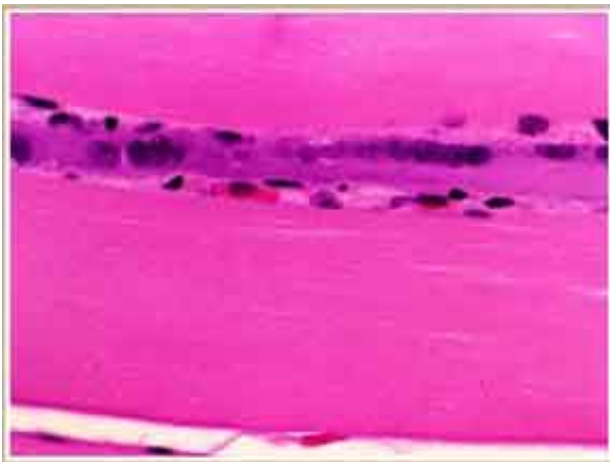

- Regenerating
- Invaded by macrophages
- Degenerating
- Infested by toxoplasmosis

QUESTION 3**1 points****Save Answer**

This image (Gomori trichrome stain) is most consistent with:



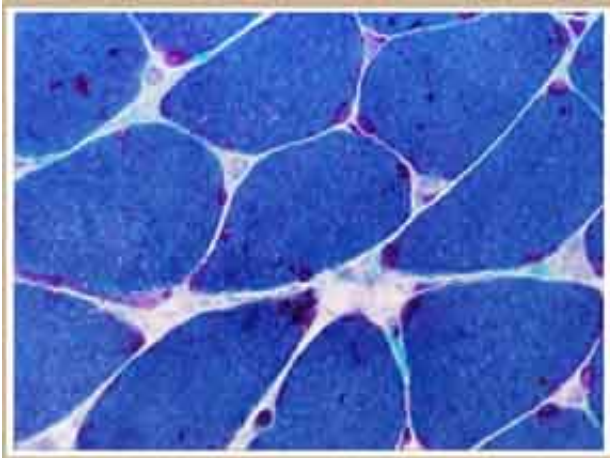

- Nemaline myopathy
- A neurogenic disease
- Inclusion body myositis
- Mucormycosis of skeletal muscle

QUESTION 4**1 points****Save Answer**

The abnormal fiber that is seen with Gomori trichrome staining is typical of:



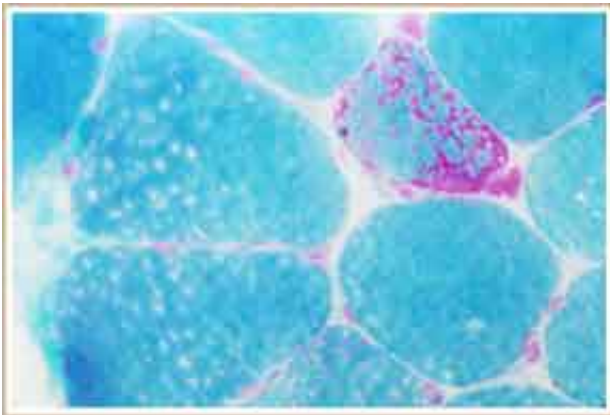

- Hypoxia
- A mitochondrial disorder
- Polymyositis
- Nemaline myopathy

QUESTION 5**1 points****Save Answer**

This peripheral nerve specimen shows features most consistent with:



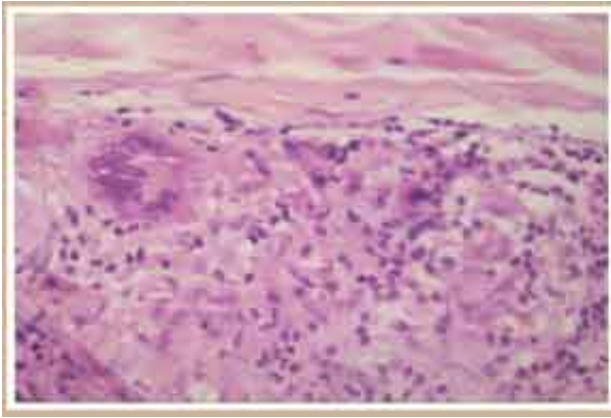

- Vasculitis
- Perineuritis
- Sarcoidosis
- Tuberculosis

QUESTION 6**1 points****Save Answer**

The findings shown on this ATPase reacted section at pH 9.4 are consistent with:



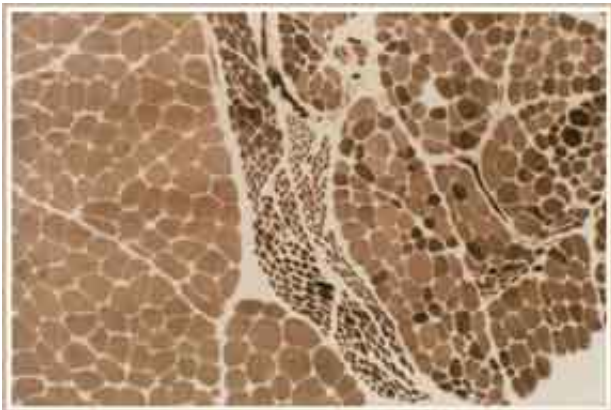

- Chronic axonal neuropathy
- Anterior horn cell disorder
- Chronic radiculopathy
- All of the above.

QUESTION 7**1 points****Save Answer**

The structure identified by the arrow is:



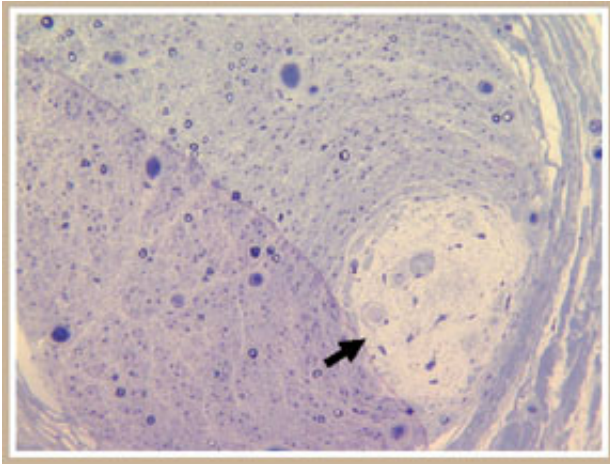

- An amyloid deposit
- A nerve infarction
- A Renaut body
- A perineuroma

QUESTION 8**1 points****Save Answer**

Invasion of non-necrotic fibers by inflammatory cells is characteristic of:



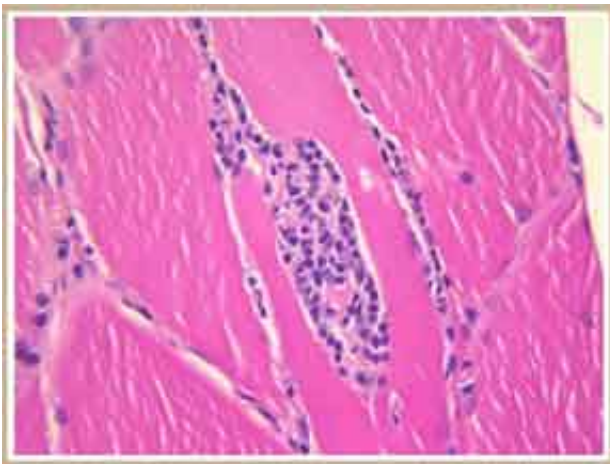

- Dermatomyositis
- Most toxic myopathies
- Polymyositis
- McArdle s Disease

QUESTION 9**1 points****Save Answer**

Nerve biopsy is most useful in identifying which of the following cause of neuropathy.

- A. Diabetes mellitus
- B. Uremia
- C. Vasculitis

- D. Porphyria
- E. Charcot-Marie-Tooth Type 2

QUESTION 10**1 points****Save Answer**

Which of the following muscle biopsy preparations is most useful for analysis of the widest spectrum of histopathologic abnormalities?

- A. Frozen section
- B. Paraffin section
- C. Electron Microscopy
- D. Teased fiber

Click Save and Submit to save and submit. Click Save All Answers to save all answers.

Save All Answers**Save and Submit**